

FIG. 1A

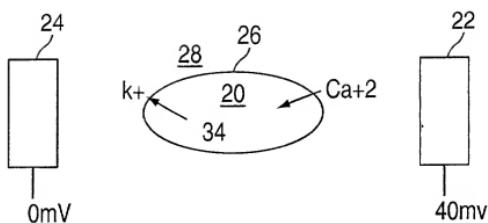

FIG. 1B

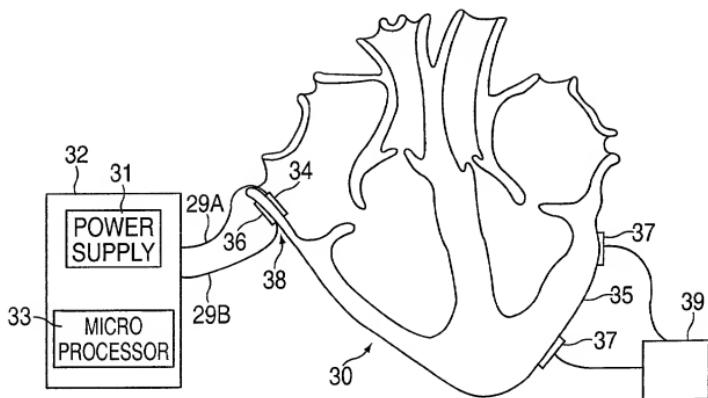

FIG. 2

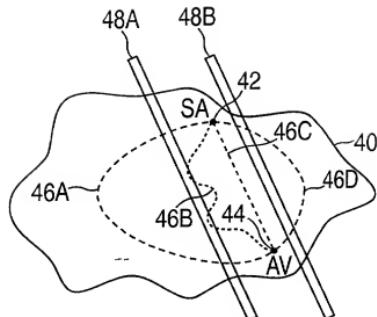

FIG. 3

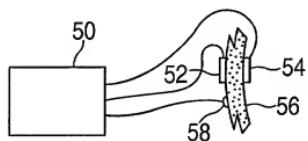

FIG. 4A

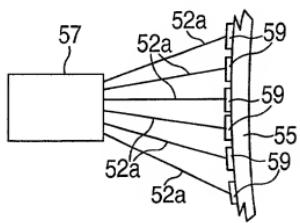

FIG. 4B

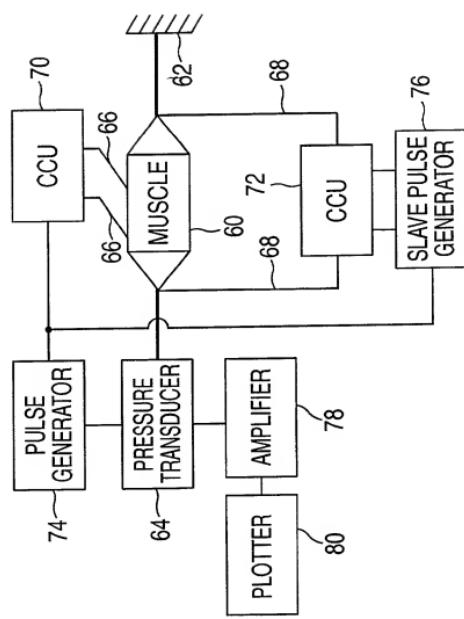

FIG. 5

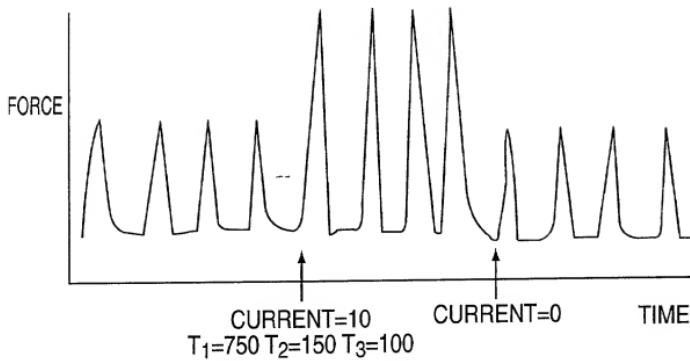

FIG. 6A

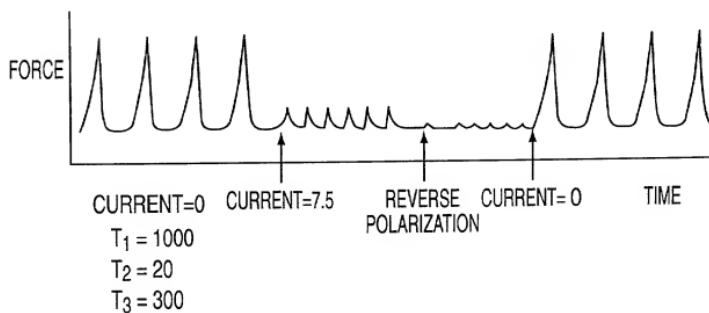

FIG. 6B

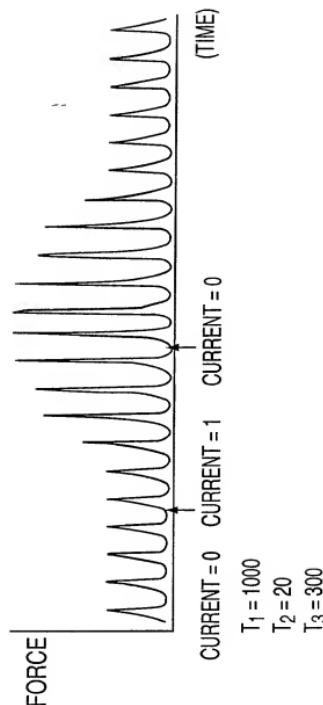

FIG. 6C

7/25

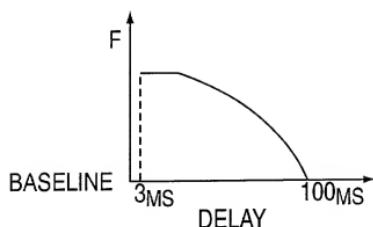

FIG. 7A

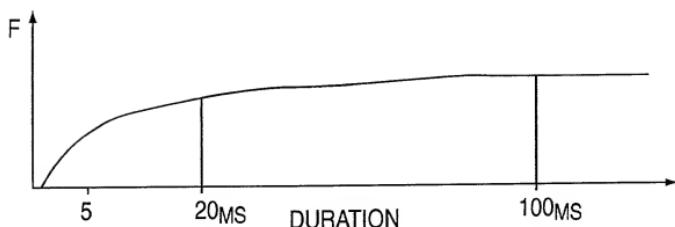

FIG. 7B

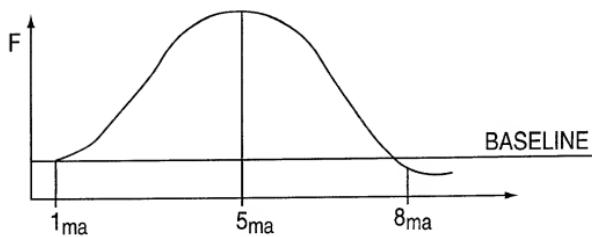

FIG. 7C

8/25

EFFECT ON PULSE RATE

RIGHT ATRIUM MUSCLE



FIG. 8A

9/25

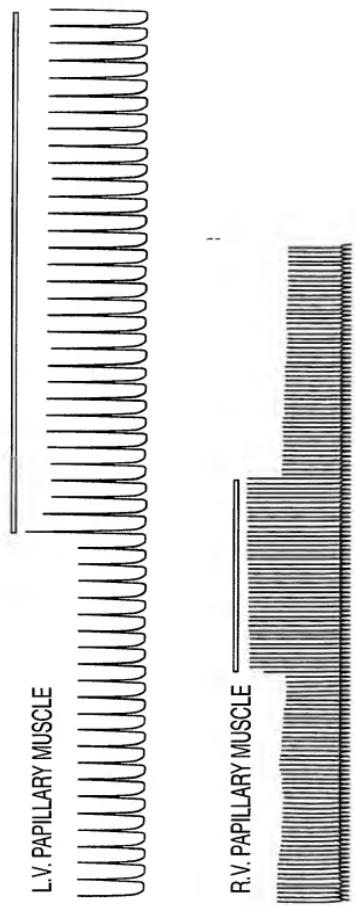

FIG. 8B

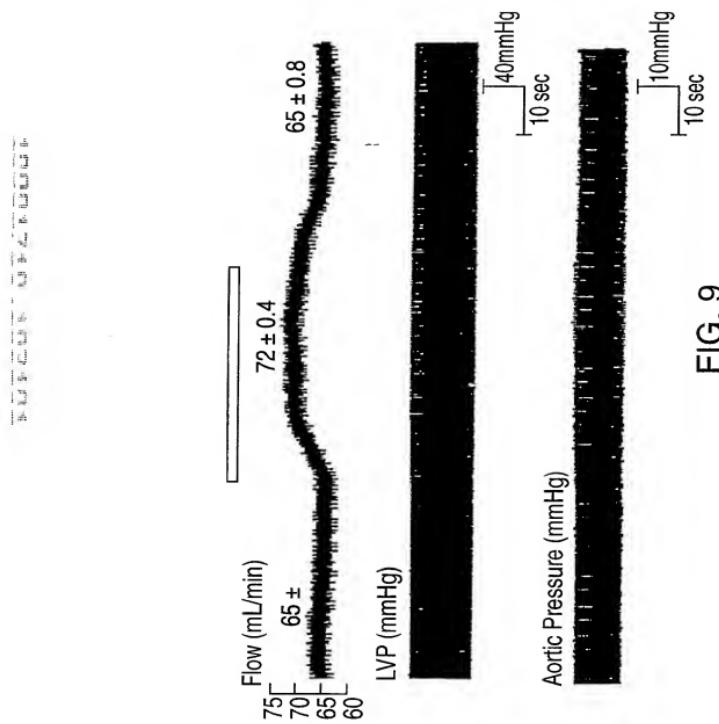

FIG. 9

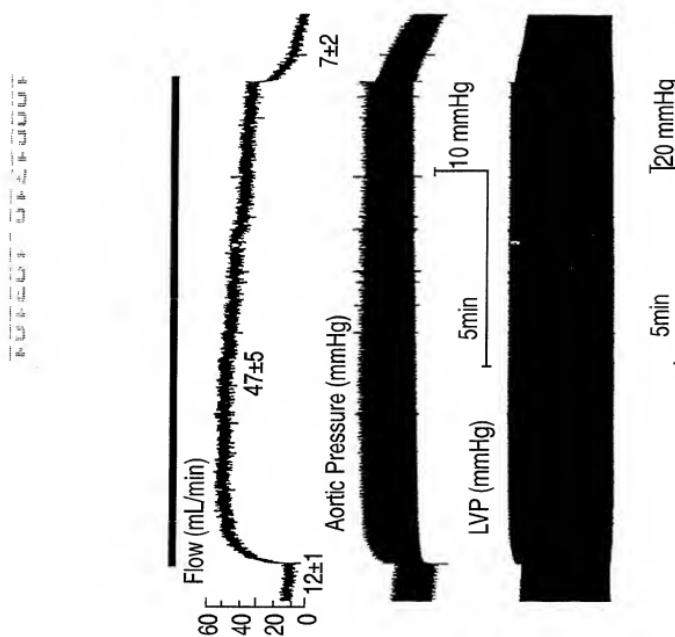

FIG. 10

12/25

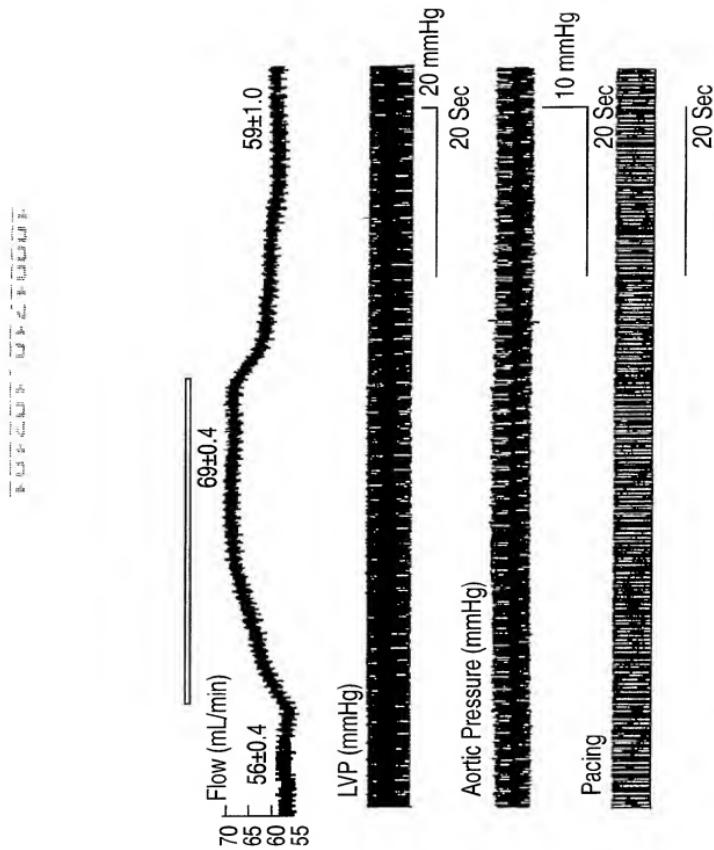

FIG. 11

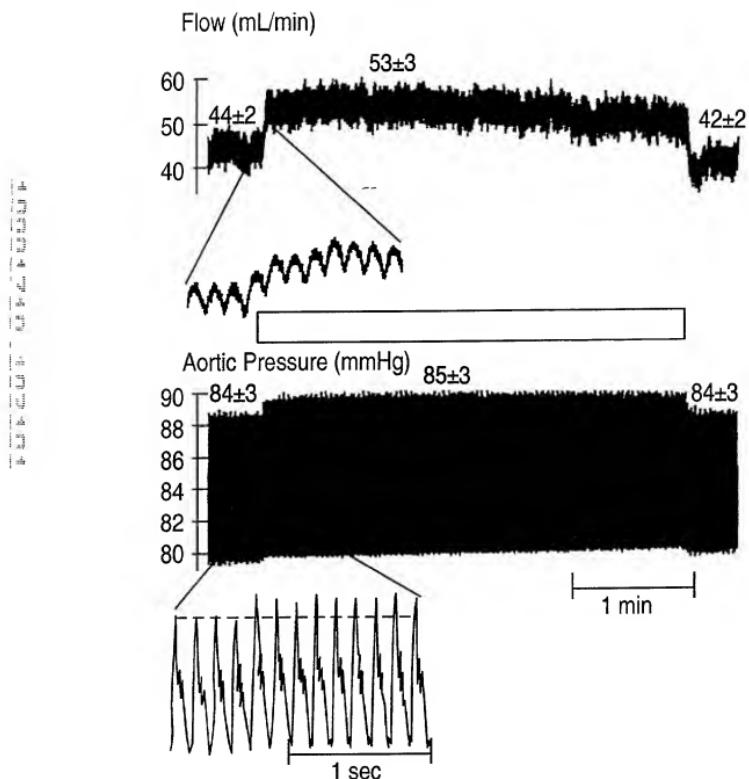

FIG. 12

14/25

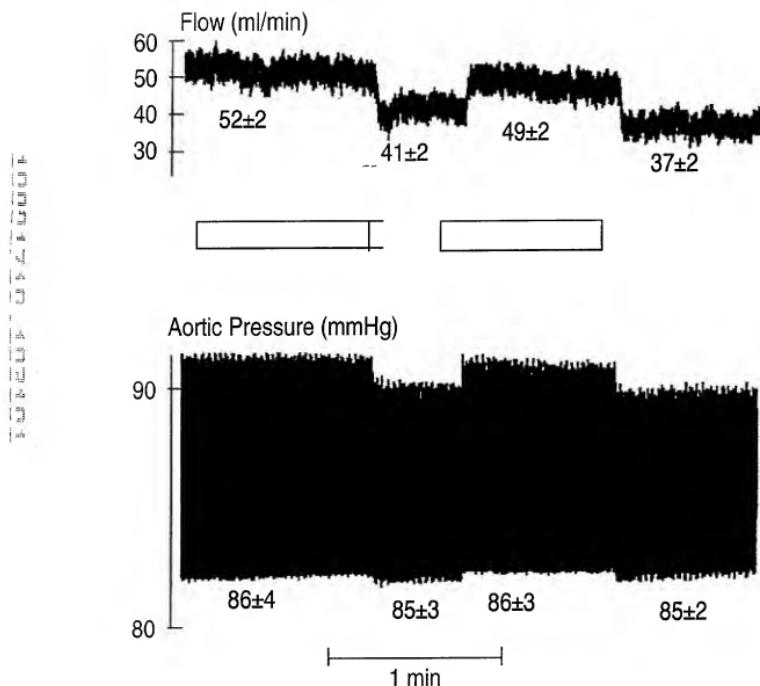

FIG. 13

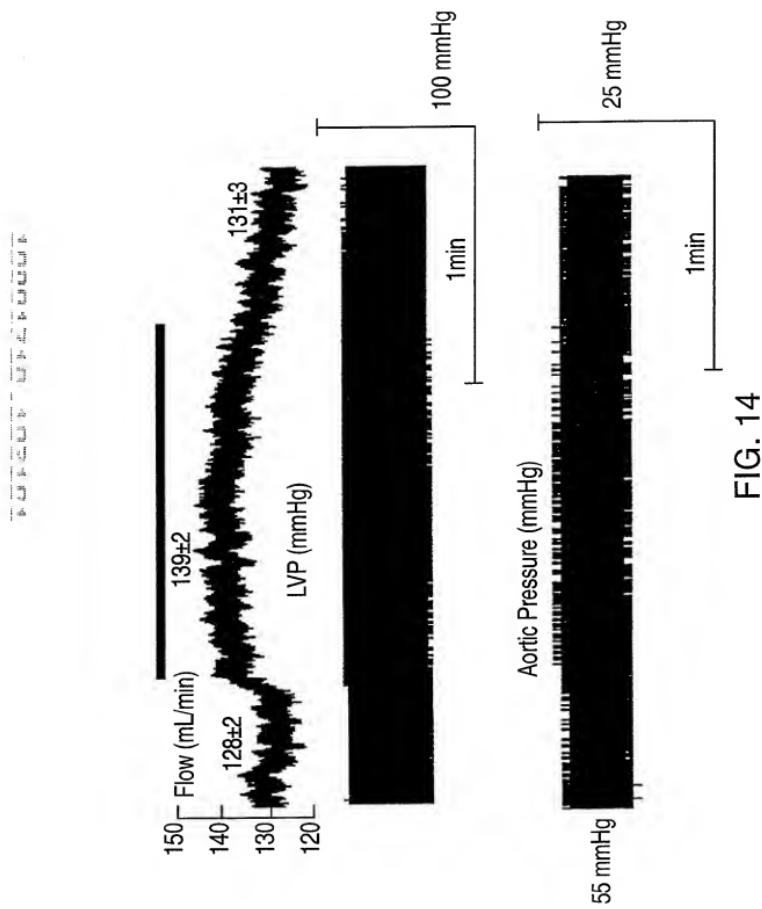

FIG. 14

FIG. 15

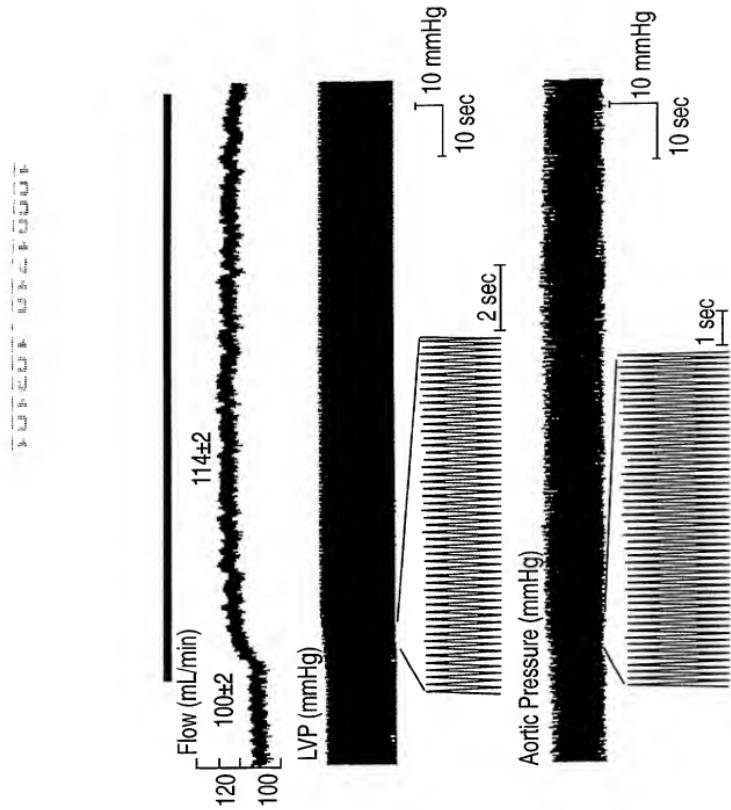

FIG. 16

FIG. 17

FIG. 18A

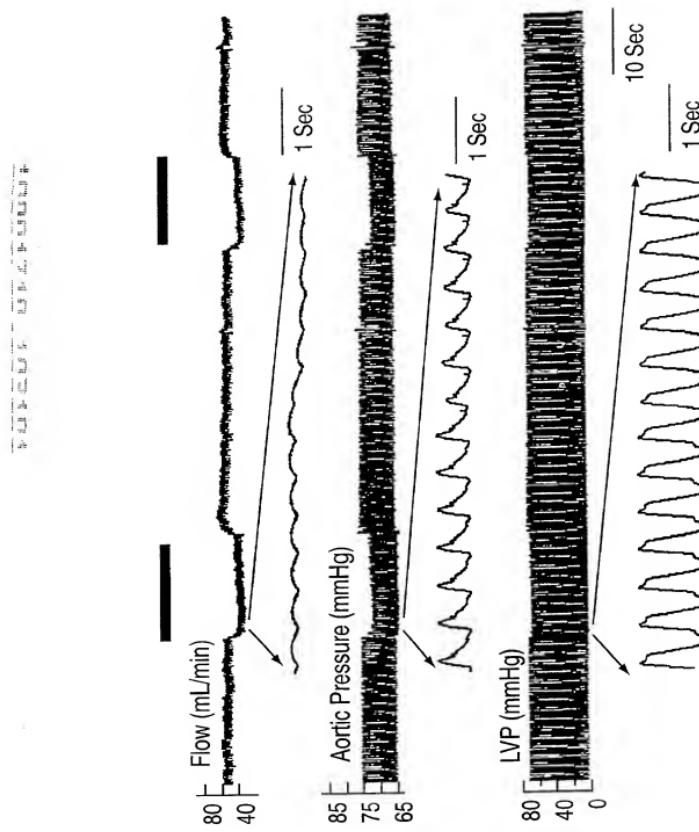

FIG. 18B

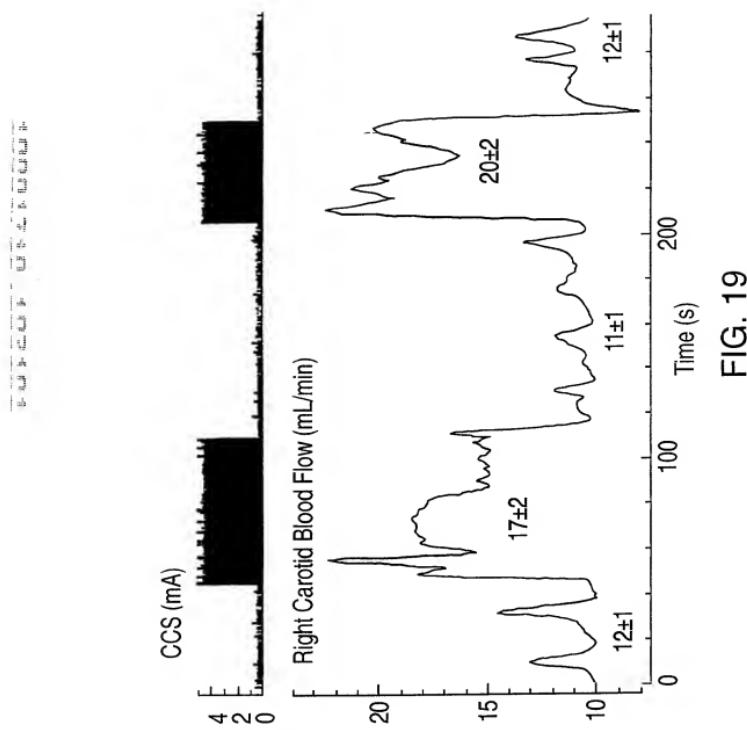

FIG. 19

22/25

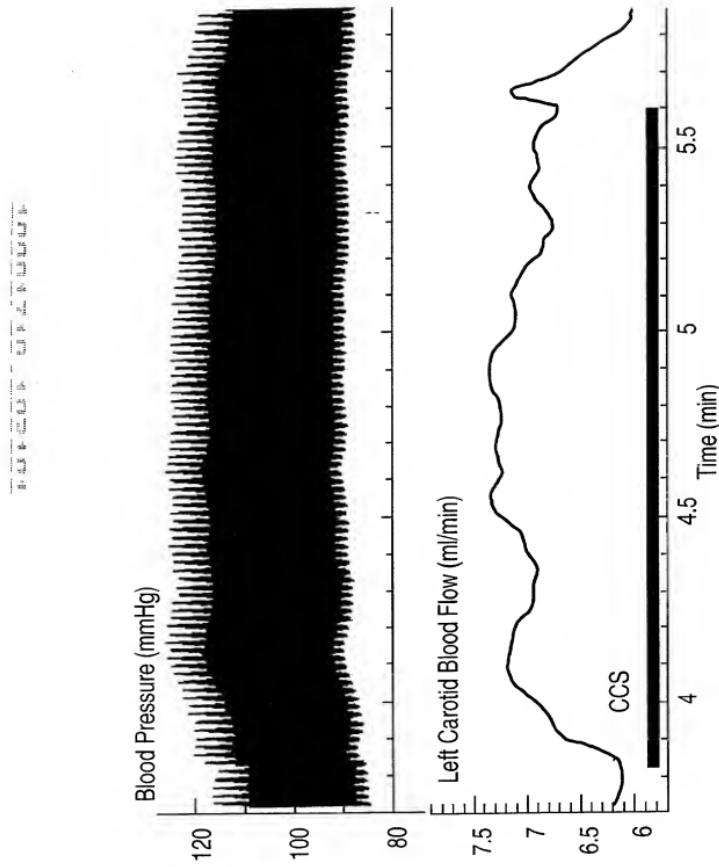

FIG. 20

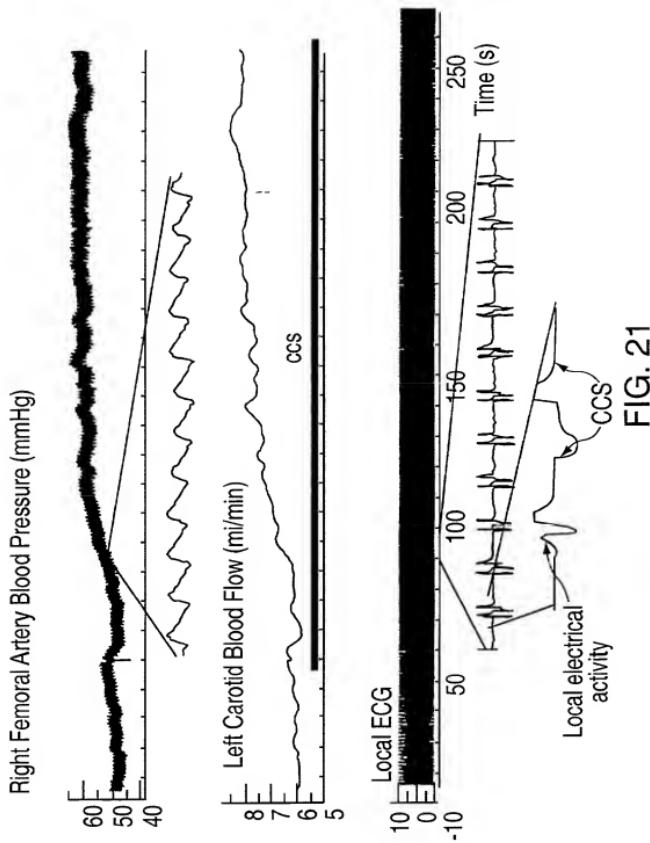

FIG. 21

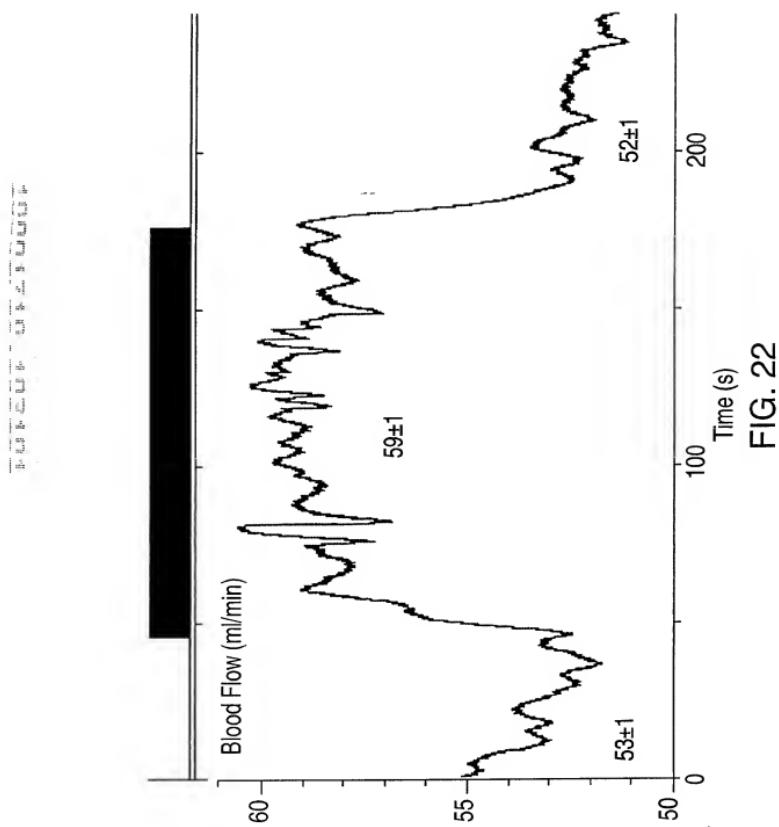

FIG. 22

